# The gut-brain axis: interactions between *Helicobacter pylori* and enteric and central nervous systems

# Jannis Kountouras<sup>a</sup>, Christos Zavos<sup>a</sup>, Stergios A. Polyzos<sup>a</sup>, Georgia Deretzi<sup>b</sup>

Aristotle University of Thessaloniki, Ippokration Hospital; Papageorgiou General Hospital, Macedonia, Greece

Carabotti *et al* [1] suggested that gut microbiota has an important role in bidirectional interactions between the gut and the central nervous system (CNS). In this regard, we considered gastrointestinal immune system and brain dialogue, particularly implicated in neuroinflammation, as a common feature of the neurodegenerative and neuroinflammatory diseases [2].

Neuroinflammation might initiate from gastrointestinal track (GIT), a vulnerable area through which pathogens influence the brain. A proposed mechanism from GIT (i.e., "little brain") infections including Helicobacter pylori (Hp) current infection to the CNS (i.e., "big brain") neuroinflammation, is that the pathogen may access the brain through the blood, the oral-nasal olfactory and the faster GIT-associated retrograde axonal transport pathways [2,3]. Specifically, Hp induces relative mechanisms and/or mediators such as the synthesis of various cytokines and/or chemokines, which may be detrimental to the CNS inflammation and/or neurodegeneration. Hp, by inducing several inflammatory mediators such as tumor necrosis factor- $\alpha$  and interleukin (IL)-6, may contribute to blood-brain barrier (BBB) disruption leading to brain neurodegenerative diseases. In addition, Hp-induced vacuolating A cytotoxin exhibits chemotactic activities to the bone marrow-derived mast cells (BMD-MCs) and induces BMD-MCs to produce proinflammatory cytokines leading to BBB dysfunction; MCs can be stimulated by corticotropin releasing hormone, also mentioned by the authors [1], including histamine, IL-8, tryptase and vascular endothelial growth factor which disrupt the BBB. Likewise, human defensins might contribute to *Hp*-related brain pathologies by modulating innate and adaptive immune system responses. Finally, activated monocytes (possibly infected with Hp due to defective autophagy resulting in Hp replication in autophagic vesicles) might also access the brain due to BBB disruption (Trojan horse theory) contributing to Hp-related neurodegeneration [2-5].

Importantly, Hippocrates wisely remarked: "all the diseases begin in the gut" and "death sits in the bowel", thereby creating the hypothesis that gut is responsible for many disorders including neurodegenerative diseases.

#### References

1. Carabotti M, Scirocco A, Maselli MA, Severi C. The gut-brain axis: interactions between enteric microbiota, central and enteric

- nervous systems. Ann Gastroenterol 2015;28:203-209.
- 2. Deretzi G, Kountouras J, Polyzos SA, et al. Gastrointestinal immune system and brain dialogue implicated in neuroinflammatory and neurodegenerative diseases. *Curr Mol Med* 2011;**11**:696-707.
- 3. Deretzi G, Kountouras J, Grigoriadis N, et al. From the "little brain" gastrointestinal infection to the "big brain" neuroinflammation: a proposed fast axonal transport pathway involved in multiple sclerosis. *Med Hypotheses* 2009;73:781-787.
- Gavalas E, Kountouras J, Deretzi G, et al. Helicobacter pylori and multiple sclerosis. J Neuroimmunol 2007;188:187-189.
- Kountouras J, Tsolaki M, Gavalas E, et al. Relationship between Helicobacter pylori infection and Alzheimer disease. Neurology 2006;66:938-940.

Departments of <sup>a</sup>Medicine, Second Medical Clinic, Aristotle University of Thessaloniki, Ippokration Hospital (Jannis Kountouras, Christos Zavos, Stergios A. Polyzos); <sup>b</sup>Neurology, Multiple Sclerosis Unit, Papageorgiou General Hospital (Georgia Deretzi), Macedonia, Greece

Conflict of Interest: None

Correspondence to: Georgia Deretzi, MD, PhD, Department of Neurology, Multiple Sclerosis Unit, Papageorgiou General Hospital, Ring Road of Nea Efkarpia, 564 29 Thessaloniki, Macedonia, Greece, Tel.: +30 2310 693943, Fax: +30 2310 677692, e-mail: gderetzi@gmail.com

Received 13 April 2015; accepted 2 May 2015

# Antiviral therapy leads to histological improvement in HBeAg-negative chronic hepatitis B patients

## Sebahat Basyigit<sup>a</sup>, Ferdane Sapmaz<sup>a</sup>, Abdullah O. Yeniova<sup>b</sup>

Kecioren Research and Training Hospital; Gaziosmanpasa University, Turkey

We read with great interest the study by Papachrysos *et al* showing that antiviral therapy leads to histological improvement in HBeAg-negative chronic hepatitis B patients [1]. We agree with the authors that long-term antiviral treatment with nucleos(t)ide analogs suppresses hepatitis B virus (HBV) replication, delays disease progression and contributes to resolution of fibrosis [2,3].

In patients with chronic hepatitis B, persistent viral replication is associated with progression of liver disease and treatment is aimed at maximal viral suppression. A number of potential baseline predictors have been suggested to have an impact on the antiviral treatment outcome: demographic (patient age, gender, body weight, duration of infection, alcohol, and/or drug abuse); histological (grading of necroinflammatory activity, staging of liver fibrosis, presence of liver steatosis); virologic (baseline HBV DNA levels, HBeAg status, HBV genotype, genetic polymorphisms); and biochemical parameters (baseline aminotransferase

levels) [4]. The authors showed that hepatic activity index and fibrosis score have significantly declined during the course of treatment. However, information is not clearly available concerning the effect of age, gender, HBV DNA level, genetic subtype, and duration of infection on the histological response to antiviral therapy. Future studies are warranted to determine the predictors associated with the efficacy of antiviral treatment on the histological improvement.

#### References

- 1. Papachrysos N, Hytiroglou P, Papalavrentios L, Sinakos E, Kouvelis I, Akriviadis E. Antiviral therapy leads to histological improvement of HBeAg-negative chronic hepatitis B patients. Ann Gastroenterol 2015;28:374-378.
- 2. Liaw YF, Sung JJ, Chow WC. Lamivudine for patients with chronic hepatitis B and advanced liver disease. N Engl J Med 2004;**351**:1521-1531.
- 3. Dienstag JL, Goldin RD, Heathcote EJ. Histological outcome during long-term lamivudine therapy. Gastroenterology 2003;124:105-117.
- 4. Kau A, Vermehren J, Sarrazin C. Treatment predictors of a sustained virologic response in hepatitis B and C. J Hepatol 2008;49:634-651.

Departments of Gastroenterology <sup>a</sup>Kecioren Research and Training Hospital, Ankara (Sebahat Basyigit, Ferdane Sapmaz); bGaziosmanpasa University, Tokat (Abdullah O. Yeniova), Turkey

Conflict of Interest: None

Correspondence to: Sebahat Basyigit, MD, Kecioren Research and Training Hospital, Department of Gastroenterology, Ankara, Turkey, Tel.: +90 5056728160, Fax: +90 3123569000, e-mail: sbuyuktemiz@yahoo.com

Received 30 June 2015; accepted 19 August 2015

## **Authors' reply**

## Nikolaos Papachrysos<sup>a</sup>, Prodromos Hytiroglou<sup>b</sup>, Lavrentios Papalavrentiosa, Emmanouil Sinakosa, Ioannis Kouvelis<sup>a</sup>, Evangelos Akriviadis<sup>a</sup>

Aristotle University, Medical School, Thessaloniki, Greece

We appreciate the comments of Dr. Basyigit et al on our recent study showing that antiviral therapy leads to histological improvement in HBeAg-negative chronic hepatitis B patients. We agree with the comment that there are numerous factors that may have an impact on the degree of fibrosis resolution. Unfortunately, in our data we did not find any correlation between the disease staging and the age of the patients (95%CI -6.4 - 5.7, P=0.91), or the viral load in the first biopsy  $(95\%CI - 4.7x10^8 - 1.4x10^8, P=0.27)$ . Male patients had a trend to have a greater change in fibrosis stage (-0.66 vs. -0.42), however the difference was not statistical significant (95%CI -0.18 - 0.38, P=0.23). In the current literature there is data that correlates the female gender and the younger age of the patients with better

outcomes in HBeAg negative chronic hepatitis B [1,2]. Our study was an observational study of a small number of patients followed up in our department and unfortunately we did not have enough power to show statistical significant differences between our groups (N=50). Finally, we have no data in our group about the genetic subtype of the virus.

#### References

- 1. Bonino F, Marcellin P, Lau GK, et al. Predicting response to peginterferon alpha-2a, lamivudine and the two combined for HBeAg-negative chronic hepatitis B. Gut 2007;56:699-705.
- 2. Kau A, Vermehren J, Sarrazin C. Treatment predictors of a sustained virologic response in hepatitis B and C. J Hepatol 2008;49:634-651.

<sup>a</sup>Fourth Unit of Internal Medicine (Nikolaos Papachrysos, Lavrentios Papalavrentios, Emmanouil Sinakos, Ioannis Kouvelis, Evangelos Akriviadis); Department of Pathology (Prodromos Hytiroglou), Aristotle University, Medical School, Thessaloniki, Greece

Conflict of Interest: None

Correspondence to: Nikolaos Papachrysos, Fourth Unit of Internal Medicine, Aristotle University, Medical School, Konstantinoupoleos 49, 54642 Thessaloniki, Greece, Tel.: +46 30739127319, Fax: +30 2310 992940, e-mail: nickpapachrisos@gmail.com

Received 20 August 2015; accepted 21 August 2015

## **Familial inflammatory bowel** diseases in Northwest Greece

## Konstantinos H. Katsanos, Anna Giga, Dimitrios K. Christodoulou, Epameinondas V. Tsianos for the Northwest Greece IBD Study Group

School of Health Sciences, Ioannina, Greece

We read with interest the articles by Ben-Horin et al [1] and Arias-Loste [2]. Indeed, inflammatory bowel diseases (IBD), including Crohn's disease (CD) and ulcerative colitis (UC), have been recognized for many years now to include a hereditary component. Familial occurrence in IBD is probably expected to be less frequent in Greece compared to Northern Europe and America [3]. According to retrospective studies, first-degree familial clustering of IBD in the Mediterranean area, including Greece, seems to not exceed 7% in adult [4,5] and 8.5% in pediatric cases [6].

We herein present the results of our study aiming to record all IBD cases with familial clustering in our area. Medical records of all IBD patients followed up at the Division of Gastroenterology at the Ioannina University Hospital and the Northwest Greece IBD Study Group, were retrospectively assessed and studied concerning the existence of all other family members with a firm diagnosis of IBD.

A total of 557 patients with IBD were analyzed and 32 families with at least 2 IBD affected members (first- and second-degree

relatives) were recorded. Among these 557 patients, 331 were male (59.4%) and 226 female (40.6%). Among male patients, 211 (63.7%) had UC, 75 (22.7%) had CD and 45 (13.6%) had undetermined colitis (IC). Among females, 145 (64.2%) had UC, 64 (28.3%) CD, and 17 (7.5%) IC. Thirty-two families with at least 2 IBD affected members (first- and second-degree relatives) were recorded, totaling 69 patients. Among these families, there were 26 (81.3%) with concordant diagnoses and 6 (18.7%) with disconcordant diagnoses (Table 1).

 ${\bf Table~1~Intrafamilial~inflammatory~bowel~diseases~(IBD)~in}\\ {\bf Northwest~Greece}$ 

Family	Concordance	1st Family member with IBD	2 <sup>nd</sup> Family member with IBD
1 <sup>st</sup>	С	Father UC (2000) left sided	Son UC (2008) left sided
2 <sup>nd</sup>	С	Son CD (2001) left sided	Uncle CD (2000) left sided
3 <sup>rd</sup>	С	Brother CD (2002) ileocolitis	Sister CD (2007) ileitis (twins) Sister CD (2008) ileitis
$4^{ m th}$	С	Sister UC (2003) pancolitis	Sister UC (2000) left sided
5 <sup>th</sup>	С	Daughter UC (2009) left sided	Grandfather UC (1984) pancolitis
$6^{\mathrm{th}}$	С	Father CD (1990) left sided	Son CD (1993) left sided
$7^{\mathrm{th}}$	С	Brother UC (1987) left sided	Brother UC (1992) left sided
8 <sup>th</sup>	С	Mother UC (1980) left sided	Son UC (1989) left sided
9 <sup>th</sup>	С	Brother UC (1980) left sided	Sister UC (1982) pancolitis
10 <sup>th</sup>	С	Son UC (1999) left sided	Cousin UC (1990) left sided
11 <sup>th</sup>	D	Brother CD (1999) left sided	Sister UC (2002) left sided
12 <sup>th</sup>	С	Daughter UC (1998) left sided	Grandmother UC (1990) left sided
13 <sup>th</sup>	С	Mother UC (2000) left sided	Daughter UC (2002) left sided

**Table 1** Intrafamilial inflammatory bowel diseases (IBD) in Northwest Greece

voi tiiwest c	310000		
Family	Concordance	1 <sup>st</sup> Family member with IBD	2 <sup>nd</sup> Family member with IBD
14 <sup>th</sup>	D	Son CD (1999) left sided	Son UC (1987) left sided
15 <sup>th</sup>	С	Father UC (1980) left sided	Uncle UC (1989) left sided
16 <sup>th</sup>	С	Son UC (1980) left sided	Cousin UC (1975) left sided
17 <sup>th</sup>	С	Brother UC (1992) left sided	Sister UC (2000) left sided
18 <sup>th</sup>	D	Daughter UC (1987) left sided	Uncle CD (1980) left sided
19 <sup>th</sup>	D	Brother UC (2010) left sided	Sister CD (2000) left sided
20 <sup>th</sup>	С	Son UC (2009) left sided	Grandfather UC (2000) left sided
21 <sup>st</sup>	С	Brother UC (1994) left sided	Brother UC (1990) left sided
22 <sup>nd</sup>	С	Father CD (2005) ileitis	Son CD (1992) left sided
23 <sup>rd</sup>	С	Brother UC (1986) left sided	Sister UC (2004) pancolitis
24 <sup>th</sup>	С	Brother UC (1993) left sided	Brother UC (1990) left sided
25 <sup>th</sup>	D	Son CD (1997) left sided	Grandmother UC (1990) left sided
26 <sup>th</sup>	С	Son UC (1988) left sided	Aunt UC (1987) left sided
27 <sup>th</sup>	С	Daughter UC (1986) left sided	Cousin UC (1986) left sided
28 <sup>th</sup>	С	Mother UC (1971) left sided	Daughter UC (1990) left sided
29 <sup>th</sup>	D	Sister CD (1988) left sided	Sister UC (1980) left sided
$30^{\rm th}$	С	Brother CD (2005) Ileitis	Sister CD (2000) left sided

Contd...

Table 1 Intrafamilial inflammatory bowel diseases (IBD) in Northwest Greece

Family	Concordance	1 <sup>st</sup> Family member with IBD	2 <sup>nd</sup> Family member with IBD
31 <sup>st</sup>	D	Son UC (1998) left sided	Uncles UC & CD (1990) left sided
32 <sup>nd</sup>	С	Father UC (2000) left sided	Daughter UC (2004) pancolitis

C, concordant; D, disconcordant in IBD diagnosis ulcerative colitis or Crohn's disease: UC. ulcerative colitis: CD. Crohn's disease

This study showed that any type of confirmed inheritance (first- or second-degree relatives) seems to play a role in IBD familial clustering with a crude rate of 12.4% of our IBD cohort. In this IBD cohort, there was a male predominance and a clear increase in familial UC predisposition compared to CD.

The time frame of sequential diagnoses, like a domino effect, in many of these families we described herein, points towards an environmental factor to which all siblings, and probably also their parents, were exposed during the same period of time.

Of interest, we also recorded one familial IBD case of immigrants in our area [7]. Familial IBD in immigrants have rarely been reported and seem to be of exceptional interest towards a better understanding of disease etiopathogenesis and potential risk factors related also to immigration [8]. Immigrant family cases illustrate potential bias in genetically based studies of CD that rely solely on phenotypic expression. Indeed, it seems that many people might have IBD in their genetic background but either they never express it phenotypically or they express it only under special environmental circumstances such as in the immigration land.

It would be of exceptional interest if any other family members could be investigated for any evidence of silent CD at the time of diagnosis of the disease in their siblings [9]. It can be anticipated that systematic familial screening for silent IBD cases following the first family member diagnosis may explain some of the mystery of the familial IBD aggregation.

#### References

- 1. Ben-Horin S, Tamir S, Kopylov U, et al. Familial ulcerative colitis in Israeli Jews: its prevalence and clinical severity compared to sporadic disease. Ann Gastroenterol 2011;24:285-289.
- 2. Arias-Loste MT, Castro B, Rivero M, Crespo J. Epidemiology of intrafamilial inflammatory bowel disease throughout Europe. Ann Gastroenterol 2012;25:188-192.
- 3. Tsianos EV, Katsanos KH, Christodoulou D, et al. Continuing low incidence of Crohn's disease in Northwest Greece. Dig Liver Dis 2003;35:99-103.
- 4. Triantafillidis JK, Emmanouilidis A, Manousos O, et al. Clinical patterns of Crohn's disease in Greece: a follow-up study of 155 cases. Digestion 2000;61:121-128.
- 5. Cipolla C, Magliocco A, Oliva L, Cottone M. Familial aggregation

- of inflammatory bowel disease in a Mediterranean area. Eur J Epidemiol 1996;12:205-210.
- 6. Roma ES, Panayiotou J, Pachoula J, et al. Inflammatory bowel disease in children: the role of a positive family history. Eur J Gastroenterol Hepatol 2010;22:710-715.
- 7. Katsanos KH, Karetsos V, Tsianos EV. A family report of Crohn's disease in three children immigrating from Albania to Greece and review of the literature. J Crohns Colitis 2010;4:582-585.
- 8. Tsironi E, Feakins RM, Probert CS, et al. Incidence of inflammatory bowel disease is rising and abdominal tuberculosis is falling in Bangladeshis in East London, United Kingdom. Am J Gastroenterol 2004;99:1749-1755.
- 9. Kugathasan S, Loisides A, Babusukumar U, et al. Comparative phenotypic and CARD15 mutational analysis among African, American, Hispanic and white children with Crohn's disease. Inflamm Bowel Dis 2005;11;631-638.

Division of Gastroenterology, Department of Medicine, School of Health Sciences, Ioannina, Greece

Conflict of Interest: None

Correspondence to: Epameinondas V. Tsianos, MD, PhD, FEBGH, AGAF, Professor of Internal Medicine, 1st Division of Internal Medicine and Division of Gastroenterology, Department of Medicine, School of Health Sciences, Leoforos Stavrou Niarxou, 451 10 Ioannina, Greece, Tel.: +30 26510 99736, Fax: +30 26510 07016, e-mail: etsianos@uoi.gr

Received 2 April 2015; accepted 15 April 2015

# Ex vivo tracing of pancreatic neuroendocrine tumors with bio-conjugated fluorescent quantum dots: a paradigm of nanoparticle-based diagnostics

### Emmanouil Giorgakisa, Bala Ramesha, Marilena Loizidou<sup>a</sup>

University College London; King's College Hospital NHS Foundation Trust, London, UK

We read with great interest the article published recently by Kartalis et al [1]. Our study group investigated the application of fluorescence with the use of nanoparticles as a novel hybrid imaging method of pancreatic neuroendocrine tumors (pNETs). We demonstrated that a novel biomarker, namely calreticulin (CRT), is present in pNETs and may be targeted with fluorescent gold quantum dots (AuQDs).

CRT is a ubiquitous Ca2+-binding protein with chaperone activity and a rather complex relation to various cancers: its overexpression is positively associated with various solid tumors, usually as an adverse prognostic indicator [2]; however, contrary to its positive correlation to tumorigenesis and poor cancer prognosis, CRT also seems to promote immunogenic cancer cell death.

QDs are semiconductor nanocrystals with unique optical properties, such as highly tuneable fluorescence and high photochemical stability; their relatively large surface-to-mass ratio enables them to perform as antibody or drug-carriers, attributes that provide QDs with an almost unlimited potential in cancer theranostics [3]. Our group have synthesized AuQDs with functionalized groups and bio-conjugated to anticalreticulin polyclonal antibodies (AuQD-antiCRT). These AuQDs were manufactured to emit at 800 nm on excitation in the near infrared (NIR). It can be shown that conjugated AuQDs can be targeted specifically to in vitro pancreatic adenocarcinoma cell lines and ex vivo human pancreatic lesions. With Human Research Authority approval (REC Reference: 04/q0504/1) and appropriate patient consenting, paired tissue samples from resected pancreatic specimens post-pancreatectomy were obtained and stored in liquid nitrogen. Sections were then cut on a cryostat-microtome at approximately -25°C and mounted on Vectabond coated slides for observation under laser scanning confocal fluorescence microscopy (LSCM, Nikon Eclipse TE 300). Once the fixed tissues were characterized under the LSCM, selected paired slides were incubated with AuQD-antiCRT and observed under the LSCM. The resected pancreatic specimens were further processed and evaluated by a senior histopathologist.

Among the subjects was a 61-year-old female who underwent a Whipple's procedure for what proved to be a completely resected, well differentiated neuroendocrine neoplasm, TNM stage pT3N1pMx. The photomicrographs of the pathological tissues under laser excitation before and after incubation to AuQD-antiCRT are depicted in Fig. 1. Illustrations (A) and (B) were captured by LSCM after 543 nm green laser beam excitation via a 650 nanometres/Long Pass (nm/LP) fluorescence barrier, while (C) and (D) after 488 nm blue and 650 nm/LP filtering. There was minimal signal emission after 543 nm excitation due to lower energy confirming NIR emission (A). Post-incubation with AuQDantiCRT (B), there was NIR emission (pseudocolor) in 650/LP filter cut-off and therefore CRT expression. Images (C) and (D) also demonstrate NIR fluorescence after AuQD-antiCRT incubation, more intense upon He-Ne (488 nm). These two latter photographs also demonstrate some of the architectural appearances typical of pNETs, such as the cell nests (single arrows), trabeculi (double arrows) and gyriform patterns (arrowheads).

To the authors' best knowledge, this is the first pictorial demonstration of CRT surface expression on pancreatic neuroendocrine malignancy with the use of fluorescent quantum nanotechnology and tracing of pNETs with bio-stable, non-degradable fluorophores, such as the AuQDs. These findings may facilitate further *in vivo* investigation on CRT expression on pNETs and on the application of QD-based theranostics on the detection and treatment of these conditions [4]. Finally, these findings should trigger the design of *in vivo* animal studies on the fluorescence-guided laparoscopic surgery (FGLS) after QD-labeling of CRT-rich solid pancreatic lesions [5]. The advantages of FGLS have already been described by Metildi *et al* [6]; the theranostic advantage of QD-fluorophores as both diagnostic and therapeutic tracers and carriers of immunochemical

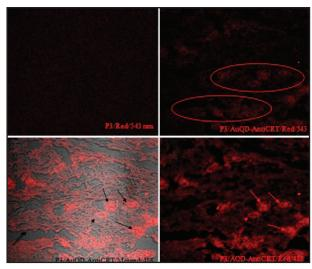

**Figure 1** Laser scanning confocal fluorescence microscopy photomicrographs illustrating a pancreatic neuroendocrine tumor before and after exposure to fluorescent gold quantum dots bioconjugated to anti-calreticulin polyclonal antibodies

tumoricidal agents and their safety for *in vivo* applications in the treatment of pNETs are yet to be developed and proven.

#### References

- Kartalis N, Pozzi Mucelli RM, Sundin A. Recent developments in imaging of pancreatic neuroendocrine tumors. *Ann Gastroenterol* 2015;28:193-202.
- Sheng V, Cheng C, Dong M, et al. Overexpression of calreticulin contributes to the development and progression of pancreatic cancer. J Cell Physiol 2014;229:887-897.
- 3. Ghaderi S, Ramesh B, Seifalian AM. Fluorescence nanoparticles 'quantum dots' as drug delivery system and their toxicity: A review. *J Drug Target* 2011;7:475-486.
- Cuenca A, Jiang H, Hochwald S, et al. Emerging implications of nanotechnology on cancer diagnostics and therapeutics. *Cancer* 2006;107:459-466.
- Giorgakis E, Loizidou M, Mavroeidis M, et al. Fluorescence-guided laparoscopic surgery: What if we could label pancreatic cancer with biomarker-conjugated fluorescent quantum nanocrystals? J Am Coll Surg 2015;220:376-377.
- Metildi C, Kaushal LS, Luiken G, et al. Advantages of fluorescenceguided laparoscopic surgery of pancreatic cancer labelled with fluorescent anti–carcinoembryonic antigen antibodies in an orthotopic mouse model. J Am Coll Surg 2014;219:132-141.

Conflict of Interest: None

Correspondence to: Emmanouil Giorgakis MD, Minimal Access Surgery & Hepatobiliary Surgery, King's College Hospital NHS Foundation Trust, Denmark Hill, London, SE5 9RS, United Kingdom, Tel.: +44 020 3299 900, e-mail: emmanouil.giorgakis@nhs.net

Received 13 May 2015; accepted 22 May 2015

<sup>&</sup>lt;sup>a</sup>Division of Surgery and Interventional Science, University College London (Emmanouil Giorgakis, Bala Ramesh, Marilena Loizidou); <sup>b</sup>Minimal Access and Hepatobiliary Surgery, King's College Hospital NHS Foundation Trust (Emmanouil Giorgakis), London, UK